Case Autoimmunitet: Figurer



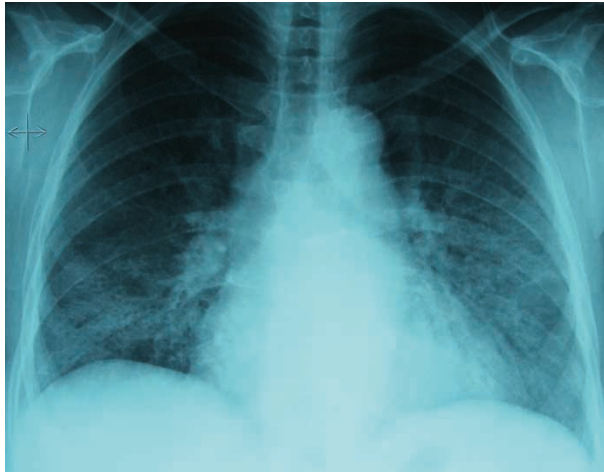

Figure1. Bilateral lower and middle zone infiltrates on chest x-ray



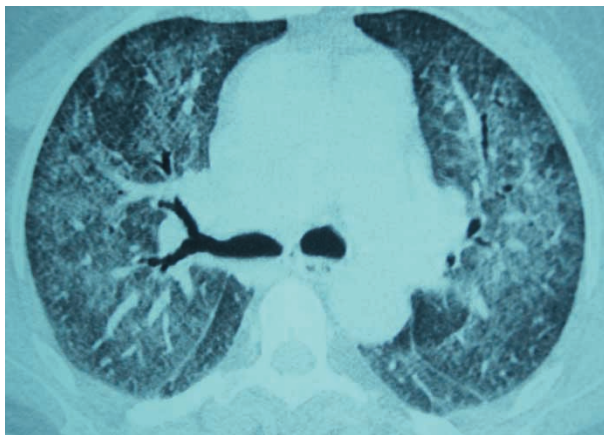

HRCT revealed bilateral, diffuse ground-glass opacifications and thickened interlobular septa.



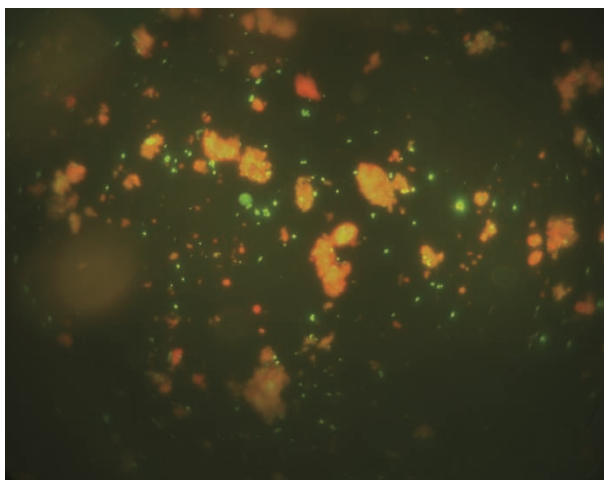

Presence of *P. carinii* with direct fluorescent antibody.